NST II Psychology NST II Neuroscience (Module 5)

Brain Mechanisms of Memory and Cognition – 2 Motion processing; spatial cognition; parietal cortex

Rudolf Cardinal

Department of Experimental Psychology

Monday 17, 24, 31 Jan; 7, 14, 28 Feb 2005; 10 am Physiology Main Lecture Theatre Slides will be at pobox.com/~rudolf/psychology



Two visual streams

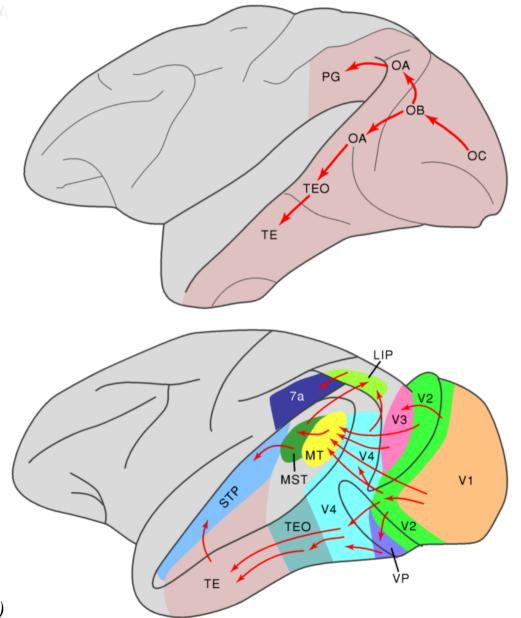

from Zigmond et al (1999)

Concurrent (parallel) processing begins at the retina

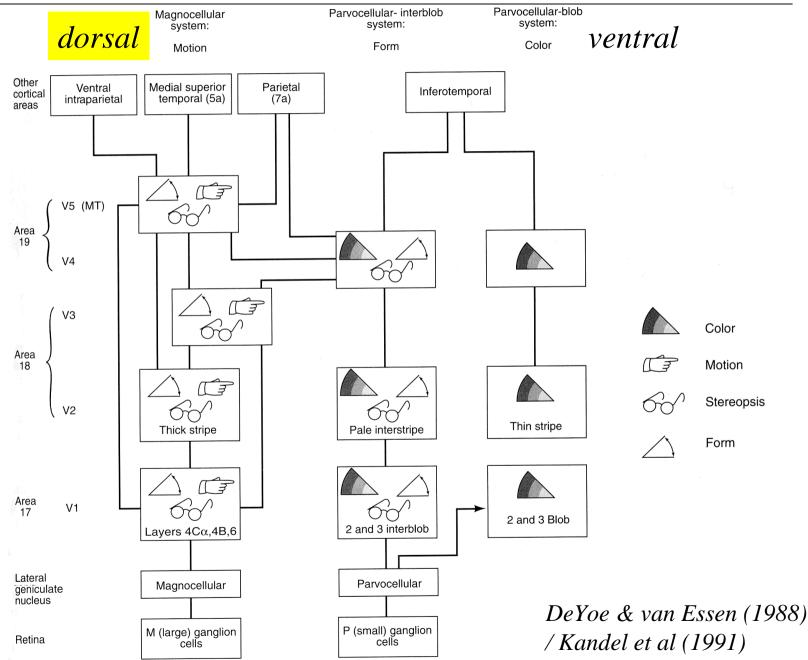

Information flow in the visual streams

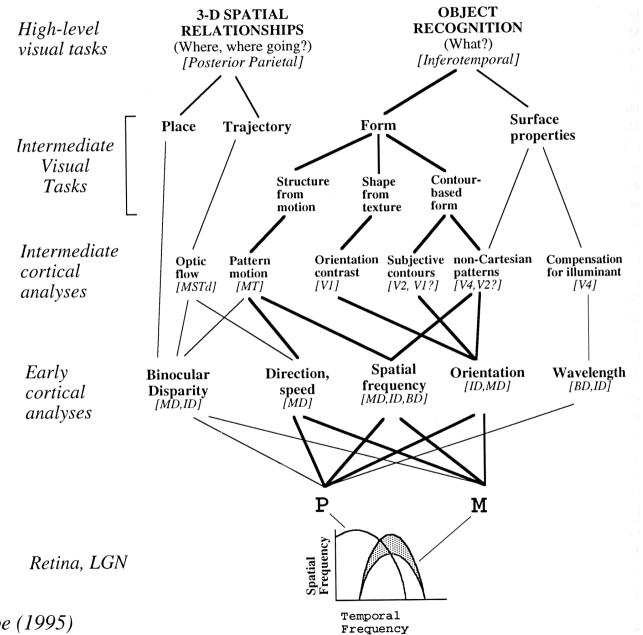

van Essen & DeYoe (1995)

Colour (V4) and motion (V5)

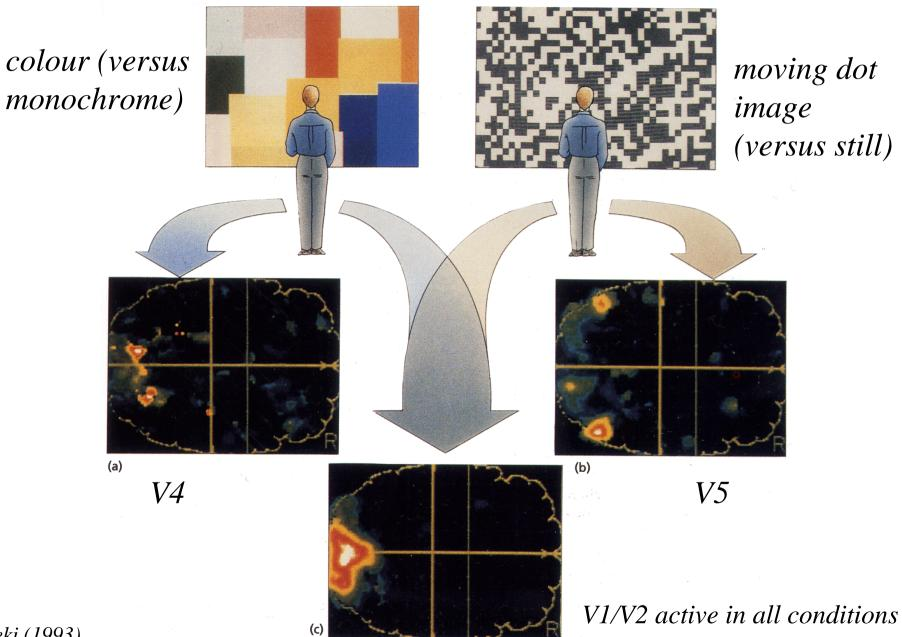

Zeki (1993)

Blindsight: residual visual function after V1 lesions

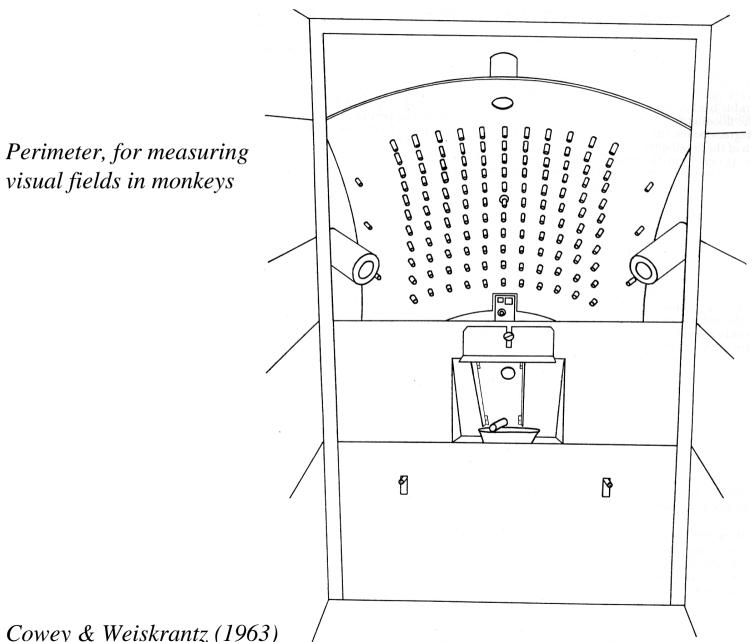

Blindsight: detection of visual stimuli without perception

Cowey & Weiskrantz (1963)

Blindsight: Helen



Fig. 15 The bilaterally destriated monkey Helen roamed freely among the objects in the test arena. She would, however, bump into the obstacle made of transparent perspex, as shown, revealing that her navigation was not based on non-visual cues. (Photographs taken from a film by N. Humphrey, and published with his kind permission.)

Blindsight: patient D.B. in a forced-choice discrimination

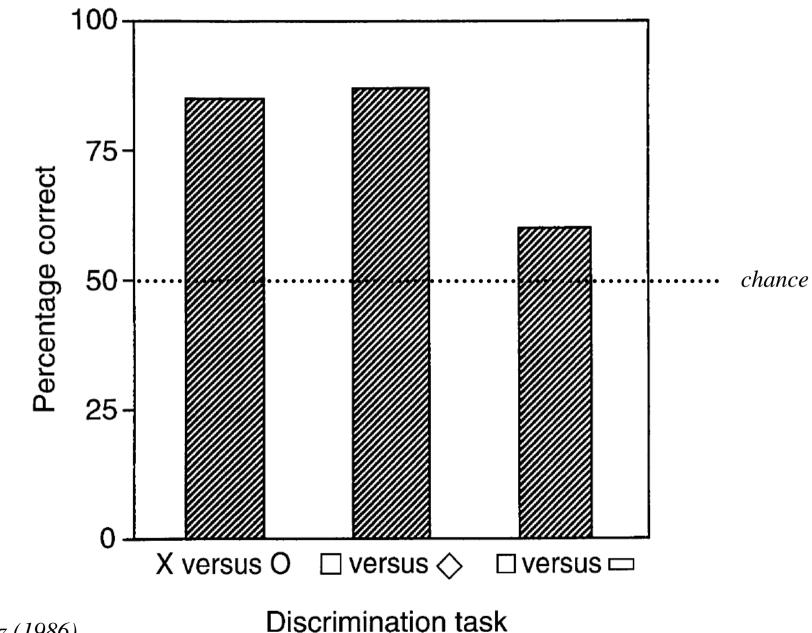

Weiskrantz (1986)

Blindsight: motion discrimination following V1 lesions

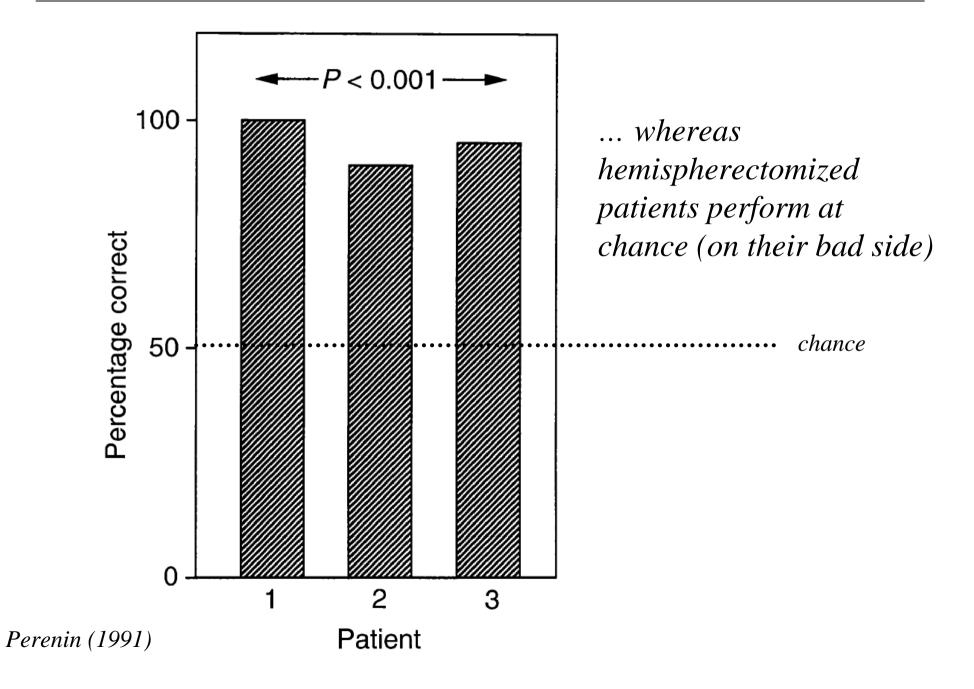

Effects of parietal cortex lesions. Bálint's syndrome; neglect

Optic ataxia: impaired visual guidance of movement

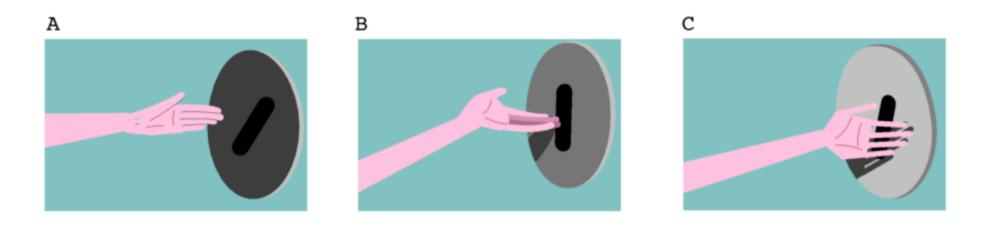

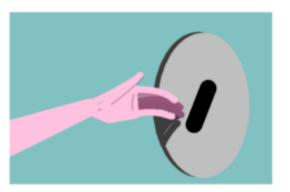

Ipsilesional field Accurate reaching

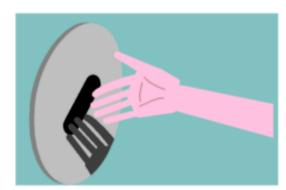

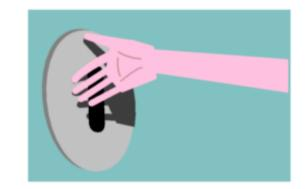

Contralesional field Orientation errors Direct

Directional errors

figure from Zigmond et al. (1999)

Simultanagnosia

'Are there circles of two different colours?'

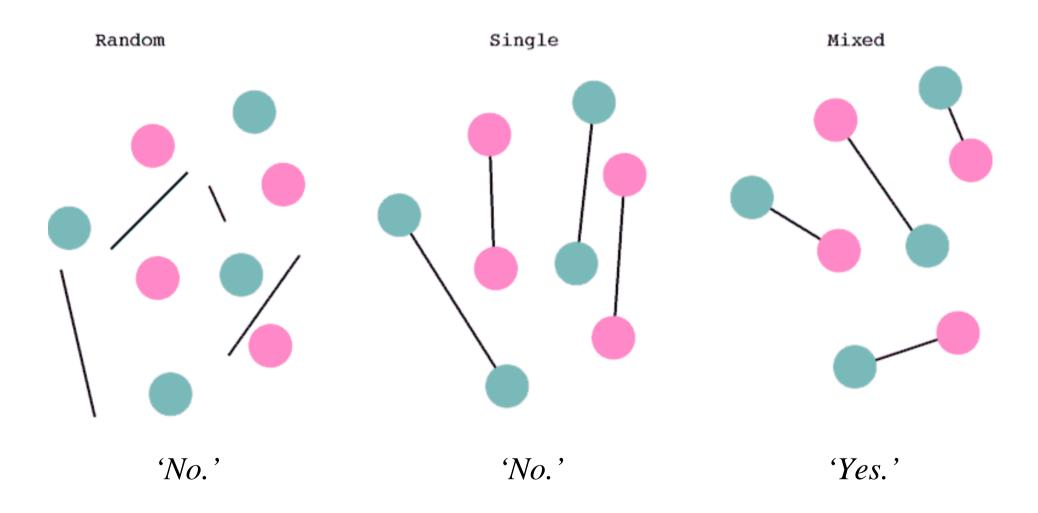

Humphreys & Riddoch (1993)

Neglect: line cancellation task

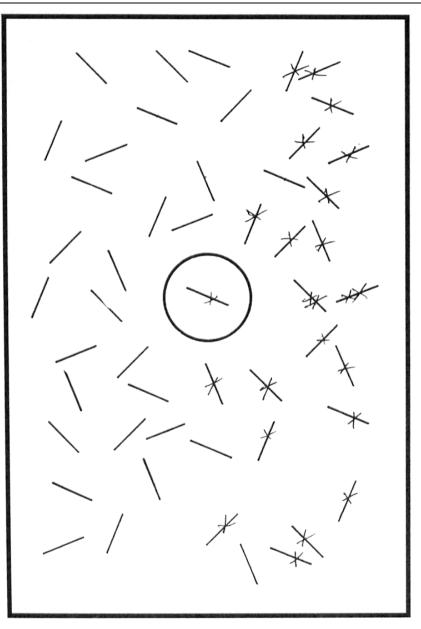

Kartsounis & Warrington, 1989

Neglect: drawings from memory

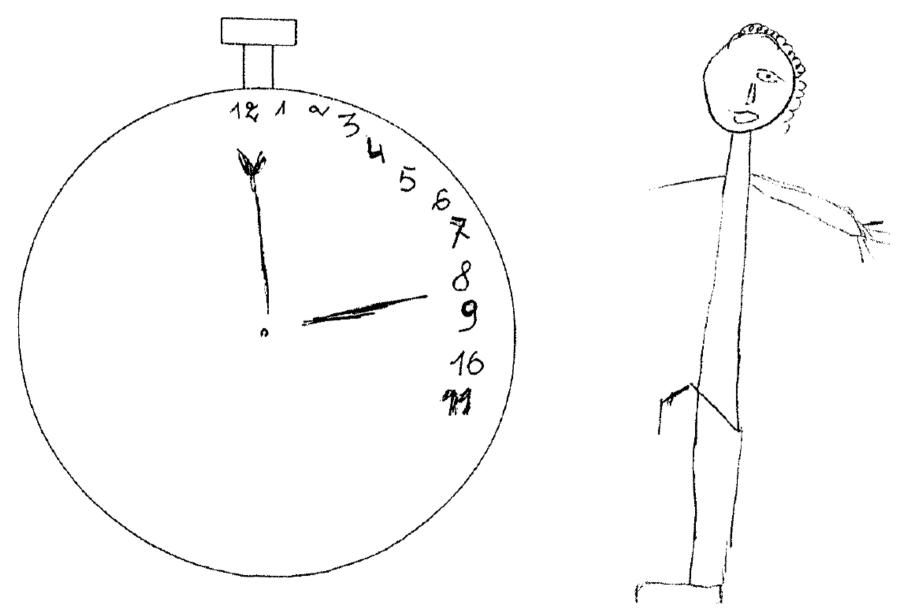

Beschin et al. (2000)

Sensory extinction following partial recovery from neglect



from Rafal & Robertson (1995)

Neglect is attentional: the Piazza del Duomo, Milan (1)



Bisiach & Luzzatti (1978)

Neglect is attentional: the Piazza del Duomo, Milan (2)





Bisiach & Luzzatti (1978)

Object-centred neglect

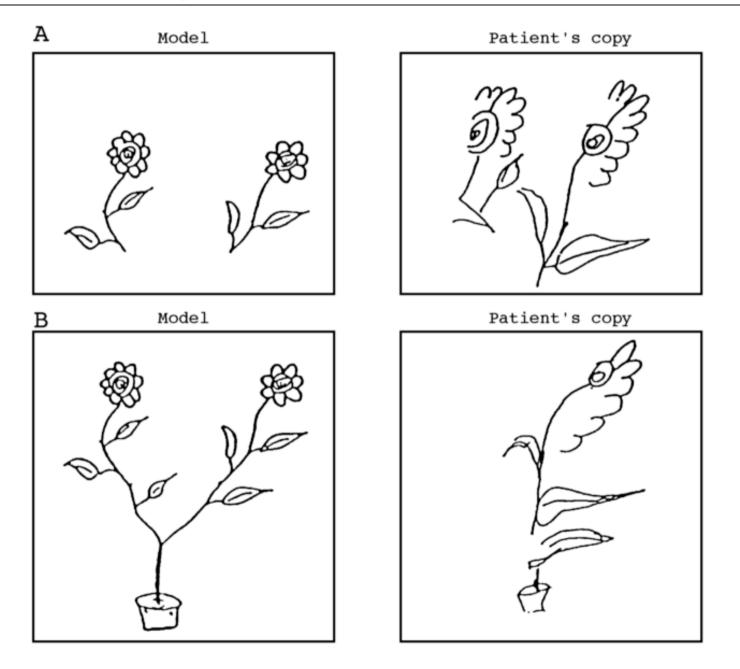

Cortical regions damaged in neglect

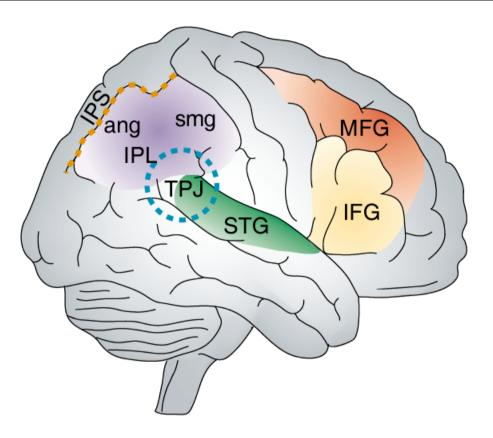

- TPJ = temporo-parietal junction
- IPL = inferior parietal lobule (ang = angular gyrus; smg = supramarginal gyrus)
- IPS = intraparietal sulcus
- STG = superior temporal gyrus
- MFG = middle frontal gyrus
- IFG = inferior frontal gyrus

Husain & Rorden (2003) Nature Rev Neuro 4: 26

Left/right asymmetry of function in the TPJ

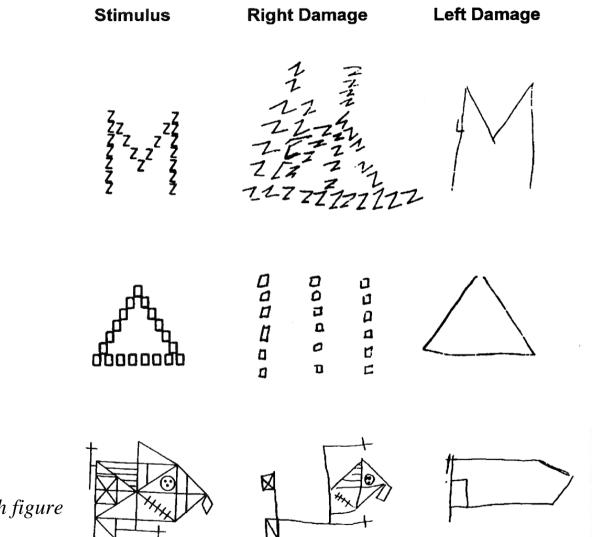

FIGURE 44.9 Examples of drawings of a stimulus by patients with left or right hemisphere damage. (Adapted from Robertson and Lamb, 1991.)

Rey-Osterreith figure

Parietal cortex: anatomy and electrophysiology

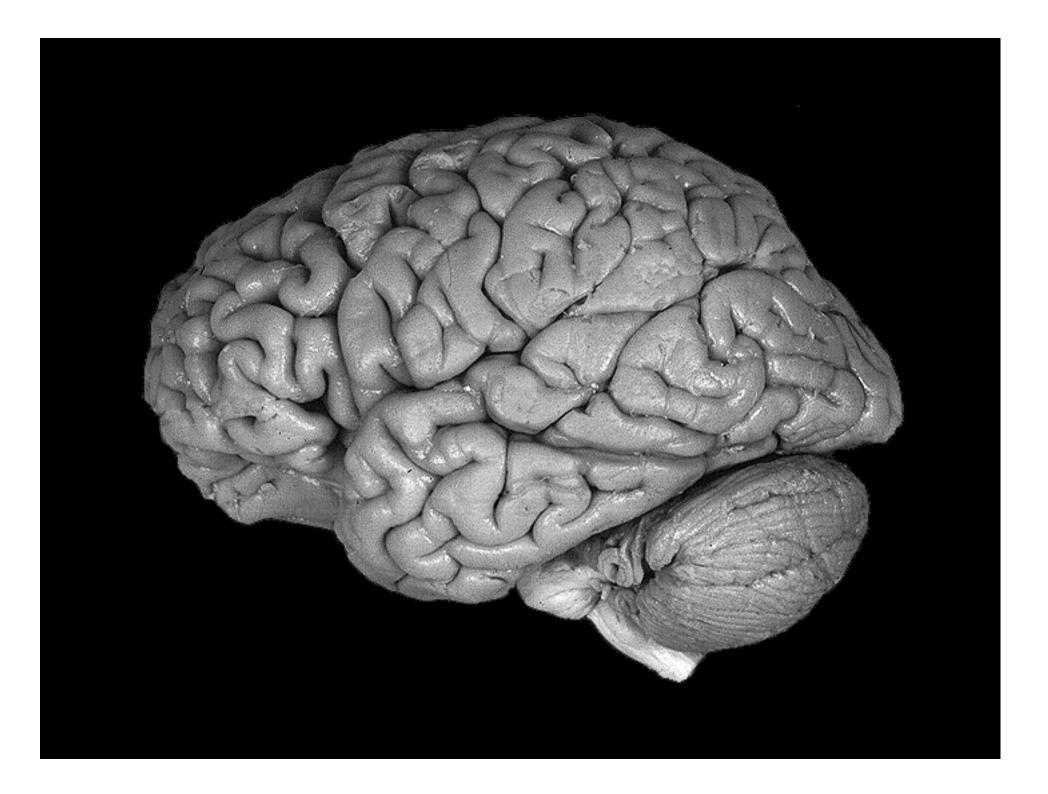

Parietal cortex (with the intraparietal sulcus 'unfolded')

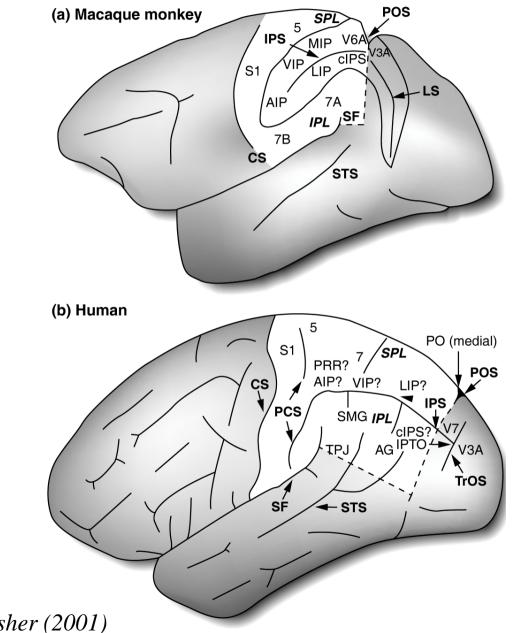

Culham & Kanwisher (2001)

A 3D world from a 2D retinal image





There are multiple monocular cues for depth, such as texture gradient, in addition to stereopsis (binocular disparity and convergence information).

(Above: stereo pair of satellite images. Left: 'Rue de Paris, temps de pluie' by Gustave Caillebotte, 1877.)

Caudal intraparietal sulcus (cIPS) and 3D spatial processing

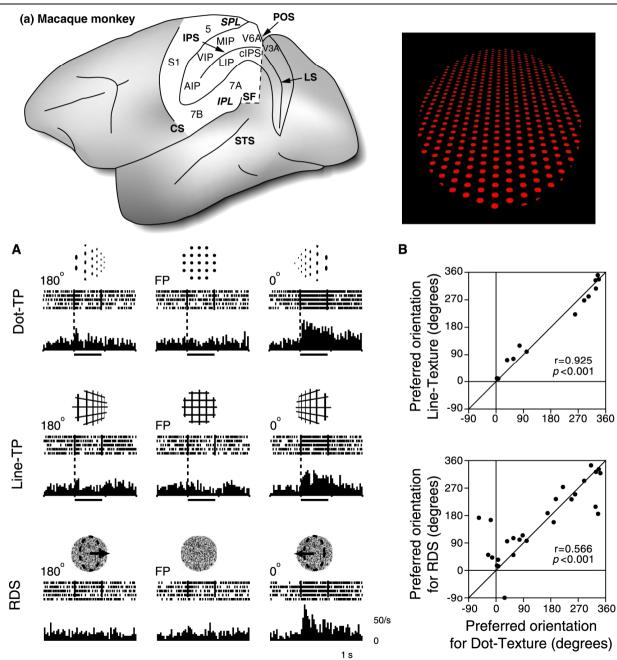

Tsutsui et al. (2002) Science 298: 409

LIP neuronal responses: updated based on planned motor acts

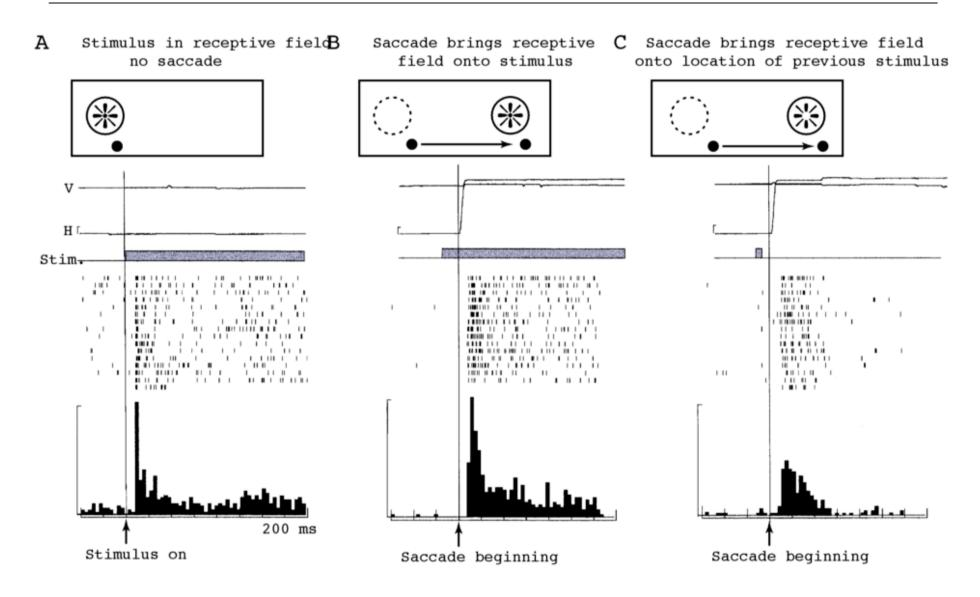

Duhamel et al. (1992) Science 255: 90

VIP neuronal responses: polymodal, 'head-centred'

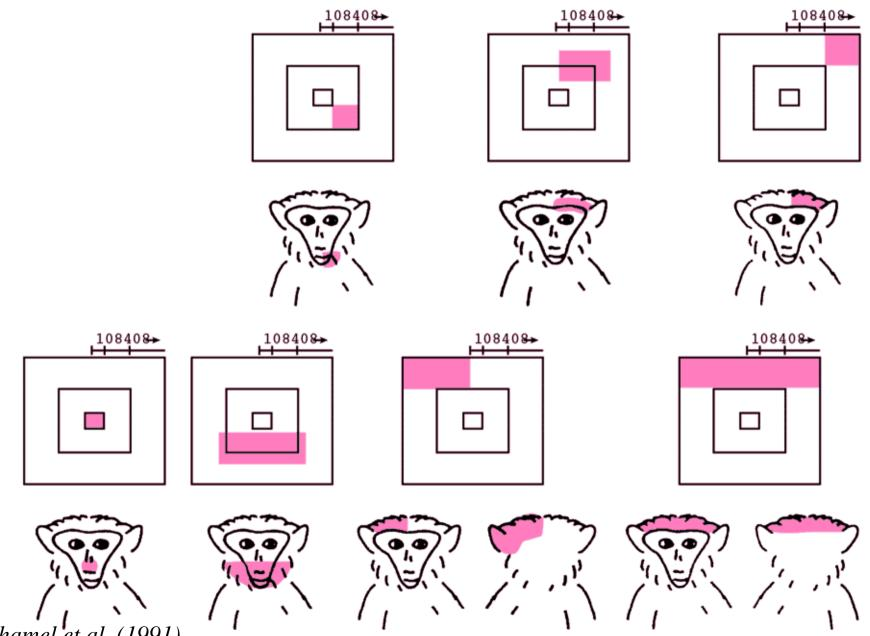

Duhamel et al. (1991)

'Head-centred' receptive fields in VIP

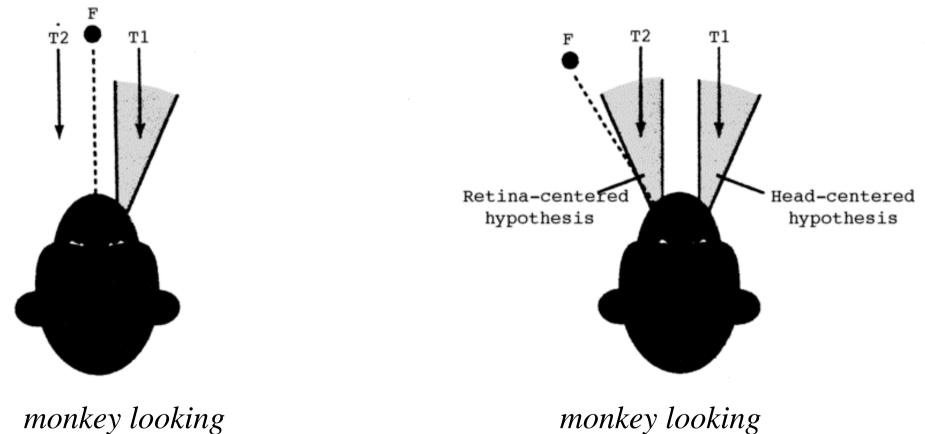

straight ahead (at F); grey = receptive field monkey looking 30° to left (at F)

Electrophysiology - 7a, 7b, AIP: visuomotor control

• 7a: Similar to LIP. Visual receptive fields; also respond to position of eyes in orbits; thus may e.g. respond best to stimulus in RF when eye in a certain position.

• 7a: Activity related to saccades, visual pursuit, and also movement of arm towards a target (N.B. relevance to optic ataxia) and manipulation of an object. *Visuomotor*.

• 7b: Response to somatosensory as well as visual input.

• **AIP:** involved in visual guidance of precise hand movements. *Visuomotor*. Receives info about 3D properties of objects from other parietal regions. Active during all phases of grasping activity.

Electrophysiology - 5: somatomotor control ('active touch')?

• 5: Predominantly somatosensory and proprioceptive input (N.B. is adjacent to primary somatosensory cortex). Responds e.g. to active touching, but not to passive visual or cutaneous stimulation.

The dorsal stream: visuomotor control

Perception of object size versus grasping

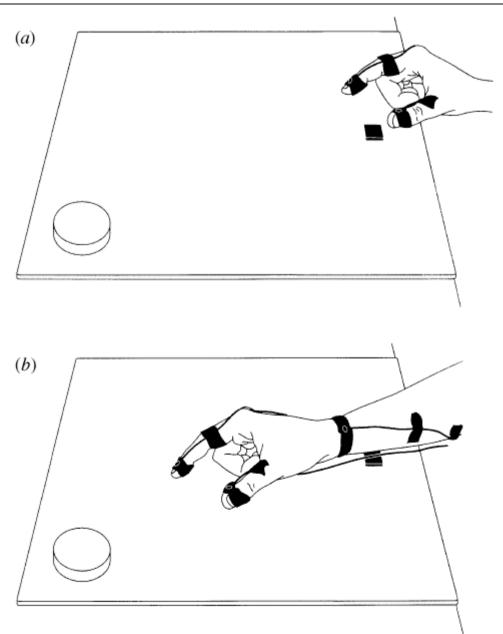

Milner (1998)

Impaired perception of object size, but normal actions

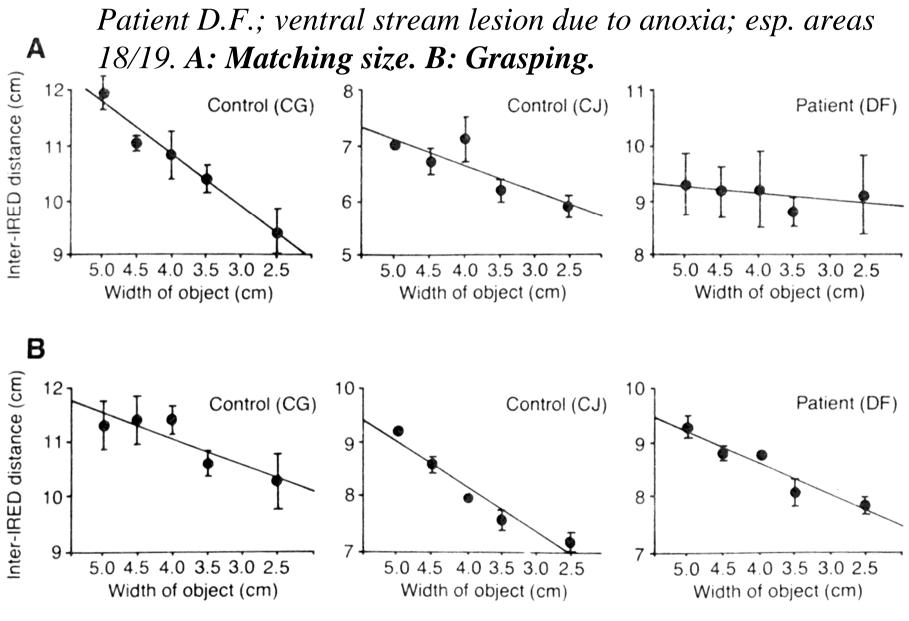

Goodale et al. (1991) Nature 349: 154

Impaired perception of orientation, but normal actions

Patient D.F.; ventral stream lesion (due to anoxia secondary to carbon monoxide poisoning); esp. areas 18/19

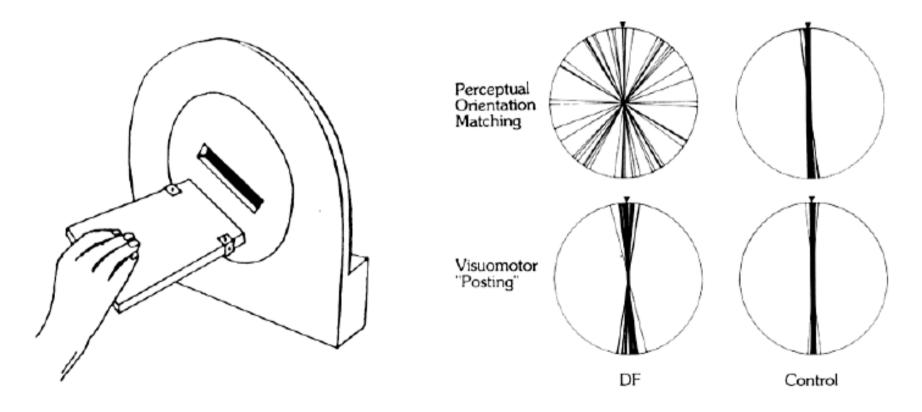

Object constancy in the ventral stream (1 - shadow)



Weiskrantz & Saunders (1984) - impaired by TE (inferotemporal) lesions, not parietal lesions

Object constancy in the ventral stream (2 - size, orientation)



FIG. 3. Photographs of all stimulus objects with size and orientation transforms. View of object in the centre of each panel is of the standard training object. The forward views are of the two size transforms, and the back views are of the two orientation transforms. The label for each panel indicates the order in which the problem was presented to each group (*see* Appendix).

Weiskrantz & Saunders (1984) - impaired by TE (inferotemporal) lesions, not parietal lesions

Summary

• Ventral stream is *object-centred*. Object detection largely irrespective of position, sometimes independent of viewpoint, etc. Required for visual awareness?

• **Dorsal stream is** *visuomotor*. High spatial precision for guidance of action. Unconscious?

• The posterior parietal cortex maintains multiple maps of space with which it can control actions; some approximate allocentric maps (independent of eye/body position to a degree).

• The posterior parietal cortex has *attentional* functions, separate from its visuomotor functions. To be continued...

